P-ISSN:2410-8863 E-ISSN:2958-6178

Vol. 1, No. 4, December 2023



# Histological Study of the Effects of Propranolol on the Kidney and Liver of

## Rabbit(Oryctolagus cuniculus)

Ahmed Abdulla Hussein <sup>1</sup>, Raad Shaalan Ibrahim<sup>2</sup>

<sup>1,2</sup> Dept. of Anatomy, Histology, College of Vet. Med., University of Diyala- Iraq.

Corresponding author: Ahmed Abdulla Hussein

ahmed.a@uodiyala.edu.iq

### **Summery**

Twelve healthy adult rabbits were included (20 to 40 mg of propranolol per rabbit daily with drinking water). The 2nd group received only water without propranolol as a control. The liver and kidneys were collected and prepared for histopathological study. After 40 days of treatment, most of animals suffer from weakness ,rough coat, loss of appetite, and lacrimation, enlargement of the liver and gall bladder ,petechial hemorrhage on the liver surface. Vacuolation of the hepatic tissue and hemorrhagic spots scattered among and within hepatic tissue. Small-droplet of fat is found in virtually all hepatocytes. This change is most often associated with long-term use of high doses of propranolol. slight enlargement of the kidney , with petechial hemorrhage edematous fluids in the parenchyma between the tubule, the kidney show loss of bowman space and thickening of the wall of proximal and distal convoluted tubules

Key words: propranolol, kidney, liver, rabbit.



This is an open access article licensed under a <u>Creative Commons</u>
Attribution- NonCommercial 4.0 International License.

#### Introduction

Propranolol (Inderal® )is one of the betarecepter-blocker used to treat abnormal heart rhythms (arrhythmias). It is also used for short periods of time to treat hypertension caused by

thyrotoxicosis and pheochromocytoma.

Its use for the treatment of arrhythmias in cats, dogs, ferrets, and horses is "off-label" or "additional indication".

In veterinary medicine, many drugs are commonly prescribed for off-label use.

P-ISSN:2410-8863

E-ISSN:2958-6178

Vol. 1, No. 4, December 2023



In such cases, veterinary instructions and precautions should be followed carefully they may differ significantly from those listed on the label (1). Propranolol used in virtually all cases where the aim is to decrease convention and decrease the heart rate. This activity will review the indications, dosages, contraindications, mechanisms, controlling and of propranolol treatment by the interprofessional health care group (2). competitive Propranolol is a adrenoceptor antagonist without agonist activity and is the prototype for comparison with other  $\beta$ -antagonists (3). Sir James Black, a British scientist, has the first attempt to use of propranolol angina pectoris treatment. Subsequently, propranolol began to gain recognition and became a widely used drug in the treatment of different cardiac diseases(4).

propranolol has been established to recover mortality and morbidity in hypertensive patients with heart failure, angina pectoris, and preexisting myocardial infarction. Also an ideal drug for hyperthyroidism-induced thyrotoxicosis (5).Propranolol has also in the treatment of uses noncardiovascular diseases. It is used as a means of migraine prophylaxis, dealing of restless leg syndrome, essential tremors, and wide using of infantile hemangioma treatment (6).

another uses of propranolol include performance anxiety, a subgroup of social phobia that happened with tachycardia, sweating, and blushing secondary to increased sympathetic nervous system beginning (7).

The other important use of propranolol in the medical field the critical importance to culture of the discovery of this drug. Like most drugs, beta-

University of Diyala, Ira P-ISSN:2410-8863

E-ISSN:2958-6178

Vol. 1, No. 4, December 2023

blockers are mainly metabolized in the

liver. About one quarter of consumed

drugs reach the systemic circulation by

first-pass metabolism in the hepatic

circulation (8).

The main member of propranolol is 4-

hydroxypropranolol, which is molded

through hydroxylation spending the

CYP2D6 enzyme(9).

In addition, as with most ingested

drugs, propranolol is primarily

eliminated by the renal system, with a

half-life of approximately 3-6 hours in

patients with healthy renal systems (8).

It might be administered orally or

intravenously. With intravenous

administration, ECGs should be

constantly monitored during slow

infusion. This way of administration is

primarily used in hospitalized

patients(9).

The effect of Propranolol to preventing

strokes weaker than that of calcium-

channel blockers and renin-angiotensin

system inhibitors (10).

Absorption of more than 1 g of

propranolol in a 24-hour period can be

lethal, causing severe bradycardia,

bradyarrhythmias, hypotension, and

bronchospasm.

If a beta-blocker overdose is suspected,

the patient must give glucagon

immediately. Glucagon has been

shown to be very effective in retreating

beta-blocker overdose, increasing heart

rate, and increasing myocardial

contractility (11).

The rabbit is a laboratory animal model

that has been used in many scientific

studies, including evaluation of new

drugs, production of vaccines, and

testing of new surgical techniques (12).

The liver of the domestic rabbit is a

Diyala Journal for Veterinary sciences Open Access Journal Published by College of Veterinary Medicine

University of Diyala, Iraq

P-ISSN:2410-8863 E-ISSN:2958-6178

Vol. 1, No. 4, December 2023



soft, lobulated organ located in the upper abdomen caudally to the diaphragm, extending between the rib arches from the right seventh rib to the left ninth rib and abutting the left and right abdominal walls (13,14). It is composed of multiple lobes, each lobule consisting of an irregular plate of hepatocytes with an intervening sinusoid that drains into a central vein. The cells are polyhedral, with eosinophilic cytoplasm and prominent nuclei (15,16).

The aim of this study is to detect the desired and un desired effects of prolonged use of propranolol drug as a histopathological effects on the liver and kidney of domestic rabbits.

#### Methodology

### **Animals and Housing Condition**

Twelve healthy mature rabbit of an average body weight (BW) of 1000

grams were obtained from the Diyala city local markets, animals were kept in the animal house, College of veterinary medicine, University of Diyala; under the laboratory conditions, with controlled room temperature 20-25°c, good ventilation, fed rodent diet and tap water.

# **Experimental Design**

Animals randomly subdivided into two groups of exposure (n = 6 rabbit for every group) and treated with (20 to 40 mg of propranolol per rabbit daily with only drinking water). The 2nd group received only water without propranolol as a control. Clinical notes made after dosing and examine the body after the end of the experiment.(17)

### 4.1.The Results

Most of the animals in the 1<sup>st</sup> group don't show any changes either in behavior or in the body weight after 20 days of treatment. After 40 days of treatment, Most of the animals suffer from weakness, lacrimation and loss of appetite (Fig.1).



Vol. 1, No. 4, December 2023

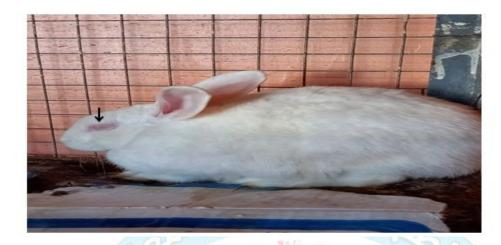

Fig.1: show animal treated after 40 days suffer from lacrimation.

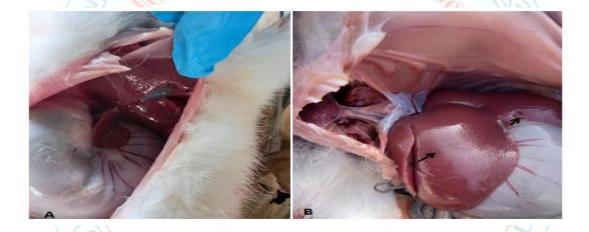

Fig.2:show the liver suffering from petechial hemorrhage (A control), (B treated)

The histopathological study of liver include petechial hemorrhage scattered within hepatic among and Vacuolation of the tissue(Fig.2). hepatic tissue. The small-droplet of fat is found in virtually all hepatocytes. This change is most often associated with mild toxicity of long term use of propranolol. Apoptosis happens (Fig. 3). Increase capsule thickness and the sinusoid diameter and hepatocyte diameter. (Tab.1)

P-ISSN:2410-8863 E-ISSN:2958-6178

Vol. 1, No. 4, December 2023



Table (1):Histometric parameters of rabbit liver

parameters	Control group	Treated group
Capsule thickness(um)	9.6± <b>0.03 SE</b>	10± <b>0.03 SE</b>
Hepatocyte diameter(um)	93± <b>0.06 SE</b>	91± <b>0.06 SE</b>
Nucleus diameter(um)	36± <b>0.03 SE</b>	35± <b>0.03 SE</b>
Sinusoids diameter(um)	41± <b>0.03 SE</b>	40± <b>0.03 SE</b>
Central vein diameter(um)	124± <b>0.08 SE</b>	123± <b>0.08 SE</b>

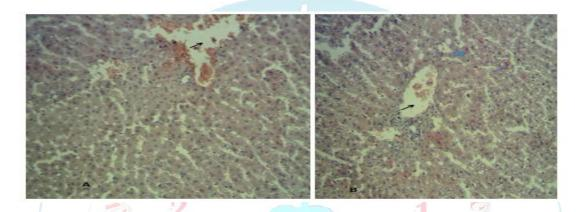

Fig.3:A. Photomicrograph from non-treated rabbit liver. B. treated animal liver showing central vein (black arrows), hemorrhage(blue arrows)(H&E 10X).

In the current study there is slight enlargement of the kidney (fig.4).

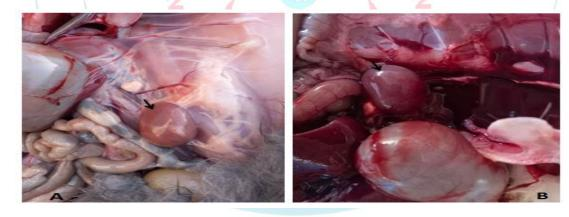

Fig.4: kidney of rabbit show petechial hemorrhage (A control), (B treated).

Animals after 60-90 days after administration of propranolol. morph pathological finding include: slight enlargement of the kidney.

Histopathological picture show the edematous fluids in the parenchyma among the tubules, the kidney show thickening of the lumen of proximal P-ISSN:2410-8863 E-ISSN:2958-6178

Vol. 1, No. 4, December 2023



and distal convoluted tubules (fig.5). Bowman capsule and cell diameter in non-treated animals are slightly larger of than that treated

animals(fig.6).Slight increase in the diameter of the kidney cells and bowman capsule (tab.2).

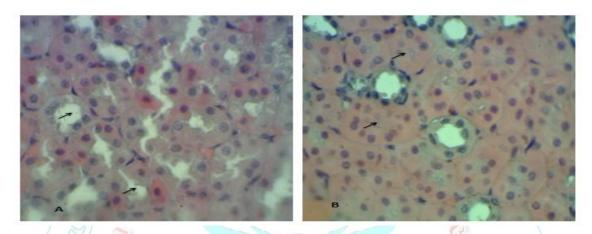

Fig.5: Histopathology of rabbit kidney that shows proximal convoluted tubule(black arrow), (A control, B treated animal kidney show bowman space(black arrows). (H & E.10x).

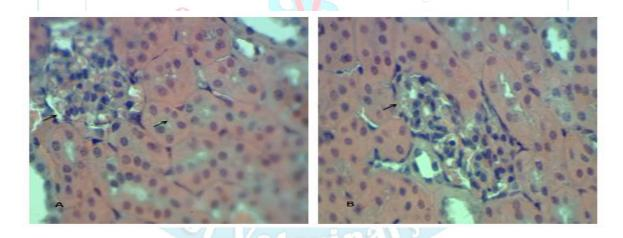

Fig.6: Histopathology of rabbit kidney(A, control, B treated kidney that shows ,bowman space of bowman capsule(black arrows). (H & E.10x).

Tab(2):Histometric parameters of rabbit kidney.

parameters	Control group	Treated group
Bowman capsule diameter(um)	295± <b>0.06 SE</b>	300± <b>0.0 SE</b>
Cell diameter(um)	90± <b>0.03 SE</b>	92 <b>±0.03 SE</b>

P-ISSN:2410-8863 E-ISSN:2958-6178

Vol. 1, No. 4, December 2023



#### **Discussion**

The histopathological study of liver include vacuolation of the hepatic tissue as well as hemorrhagic spots scattered among and within hepatic tissue. (18) found that there were varying degrees of congestion or hemorrhage in the liver, kidneys, urinary bladder, of sheep, examination of tissue sections exposed degeneration and focal necrosis of hepatocytes and necrosis of tubular epithelium in degeneration kidneys, fatty and infiltration of mononuclear inflammatory cells in liver.

The small-droplet of fat is found in virtually all hepatocytes This change is most often associated with mild toxicity of long term use of propranolol. Apoptosis happened. capsule thickness and the Increase sinusoid diameter and hepatocyte diameter.

In the current study there is slight enlargement of the kidney. Histopathological picture show the edematous fluids in the parenchyma between the tubules, the kidney show thickening of the wall of proximal and distal convoluted tubules. Bowman capsule and cell diameter in nontreated animals are slightly larger than that of treated animals. (19) noted that the kidney was significantly

aggravated in rats treated with propranolol, blood flow to the kidneys, liver and intestines significantly decreased, and injuries were aggravated. (20) noted that in contrast, these conditions were greatly improved in the rats treated by Curcumin.

### References

- Rania Gollakner, BS, DVM,
   MPH.
- 2. Shand, D. G. (1975). Propranolol. New England Journal of Medicine, 293(6), 280-285.
- 3. Kalam, M. N., Rasool, M. F., Rehman, A. U., & Ahmed, N. (2020). Clinical pharmacokinetics of propranolol hydrochloride: a review. Current Drug Metabolism, 21(2), 89-105.
- 4. Srinivasan, A. V. (2019). Propranolol: A 50-year historical perspective. Annals of Indian academy of neurology, 22(1), 21.
- 5.Hoofnagle, J. H. (2013). LiverTox: a website on drug-induced liver injury. In Drug-induced liver

P-ISSN:2410-8863 E-ISSN:2958-6178

Vol. 1, No. 4, December 2023

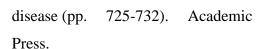

- 6. Martin, K., Bleib, F., Chamlin, S. L., Chiu, Y. E., Frieden, I. J., Frommelt, P. C., ... & Boucek, R. J. (2013). Propranolol treatment of infantile hemangiomas: anticipatory guidance for parents and caretakers. Pediatric dermatology, 30(1), 155-159.
- 7. Steenen, S. A., Van Wijk, A. J., Van Der Heijden, G. J., Westrhenen, R., de Lange, J., & de Jongh, A. (2016). Propranolol for the treatment of anxiety disorders: **Systematic** review and metaanalysis. Journal of Psychopharmacology, 30(2), 128-139.
- 8. Arnett, D. K., Claas, S. A., & Glasser, S. P. (2006). Pharmacogenetics of antihypertensive treatment. Vascular pharmacology, 44(2), 107-118.
- 9. Ripley, T. L., & Saseen, J. J. (2014). β-blockers: a review of their pharmacological and physiological diversity in hypertension. Annals of Pharmacotherapy, 48(6), 723-733.
- 10. Wiysonge, C. S., Bradley, H. A., Volmink, J., Mayosi, B. M., & Opie,



- L. H. (2017). Beta-blockers for hypertension. Cochrane database of systematic reviews, (1).
- 11. Peterson, C. D., Leeder, J. S., & Sterner, S. (1984). Glucagon therapy for β-blocker overdose. Drug intelligence & clinical pharmacy, 18(5), 394-398.
- 12. Yanni, A. E. (2004). The laboratory rabbit: an animal model of atherosclerosis research. Laboratory animals, 38(3), 246-256.
- 13. Gupta, N., Pandey, Y., Vaish, R., & Gupta, D. K. (2017). Gross and histomorphological studies of liver in neonatal rabbit (Oryctolagus cuniculus). Journal of Animal Research, 7(3), 575-579.
- 14. Trautmann, A., & Fiebiger, J. (1952). Fundamentals of the histology of domestic animals. Fundamentals of the histology of domestic animals.
- 15. Verma, A., Pathak, A., Gupta, S. K., Farooqui, M. M., & Prakash, A. (2015). Topographical and morphometrical studies on the liver in rabbit (Oryctolagus cuniculus). Indian Journal of Veterinary Anatomy, 27(2).

P-ISSN:2410-8863 E-ISSN:2958-6178

Vol. 1, No. 4, December 2023



16. Mittal, R., & Chowdhary, D. S. (2010). A pilot study of the normal measurements of the liver and spleen by ultrasonography in the Rajasthani population. Journal of Clinical and Diagnostic Research, 4(4), 2733-2736.

17.
<a href="https://www.petplace.com/article/drug-library/drug">https://www.petplace.com/article/drug-library/drug</a>
library/library/propranolol-inderal-intensol-for-dogs-and-cats.

18. Ozmaie, S., Akbari, G., Asghari, A., Sakha, M., & Mortazavi, P. (2013). Experimental oleander (Nerium oleander) poisoning in sheep: Serum

biochemical changes and pathological study. Annals of biological research, 4(1), 194-8.

19. Idrovo, J. P., Boe, D. M., Kaahui, S., Yang, W. L., & Kovacs, E. J. (2020). Hepatic inflammation after burn injury is associated with necroptotic cell death signaling. The journal of trauma and acute care surgery, 89(4), 768.

20. Mahmood, M. A. . (2023). The Biochemical, Hematological and Histopathological Changes study induced by Tramadol and treated by Curcumin in Local Male Rabbits. *Diyala Journal for Veterinary Sciences*, 1(3), 99–110.

